FIG. 1





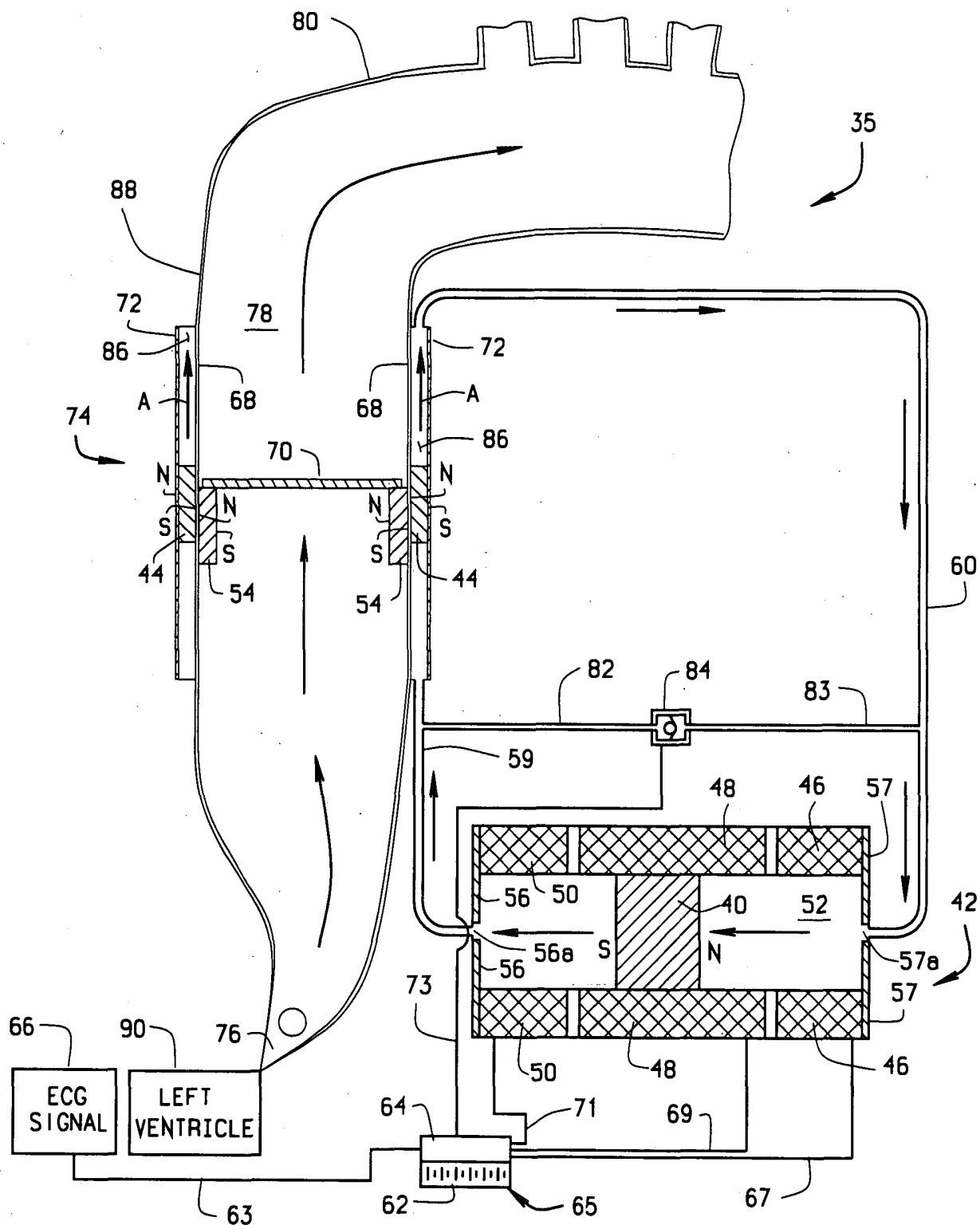

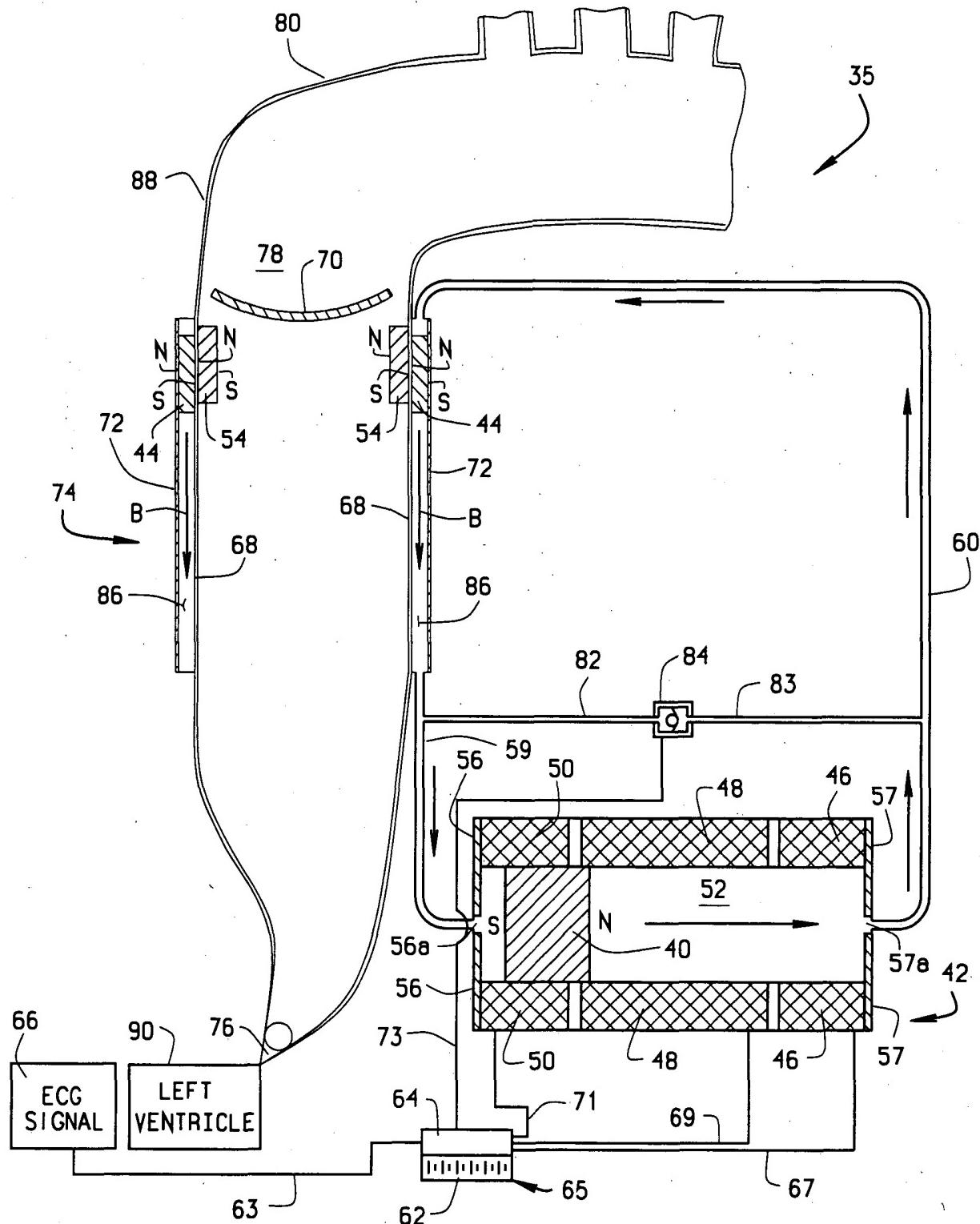

F I G . 3

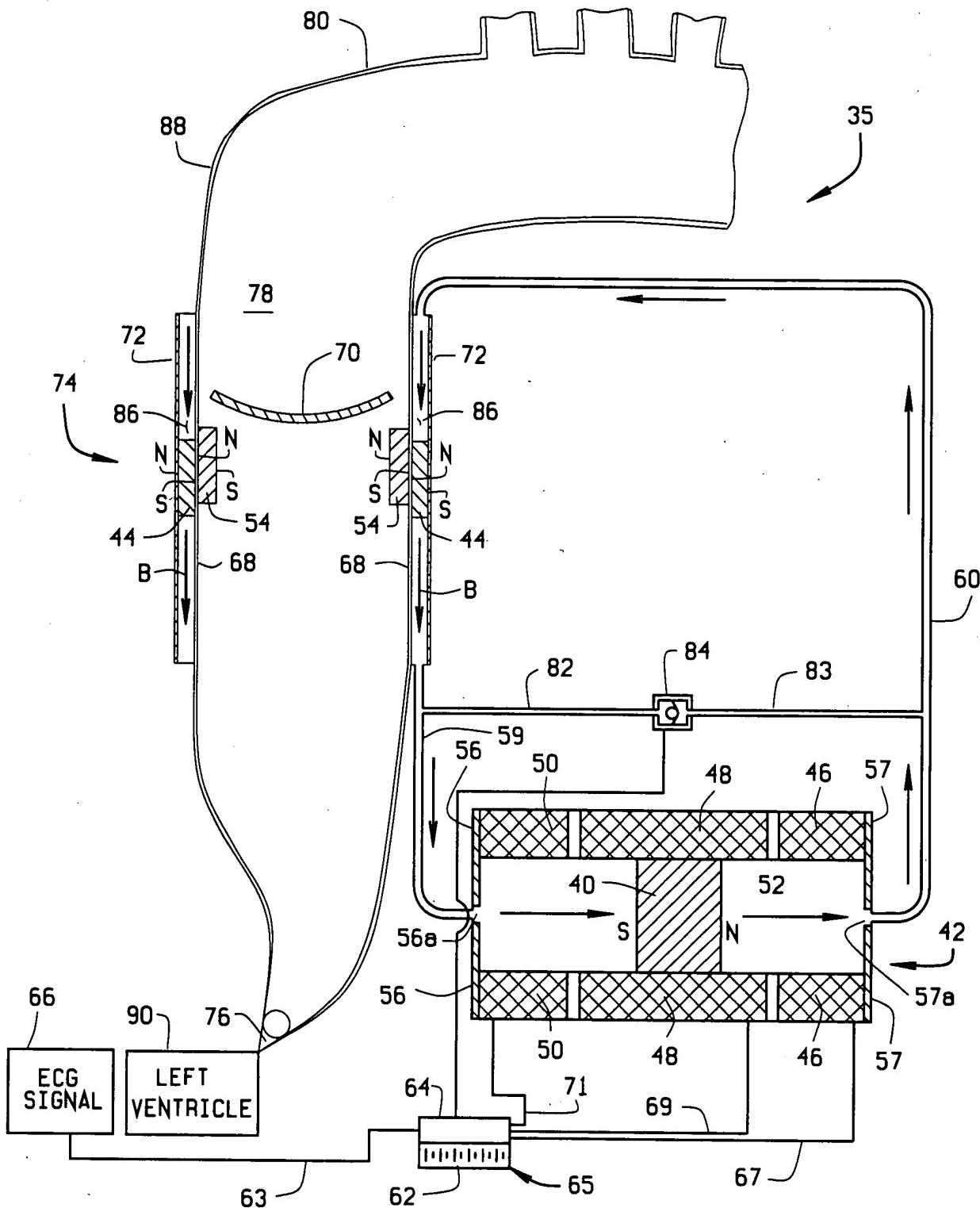

FIG. 4

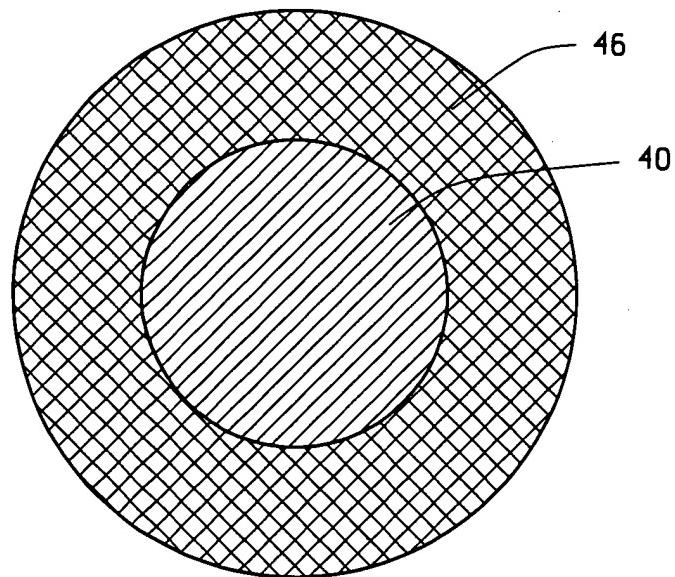

FIG. 5

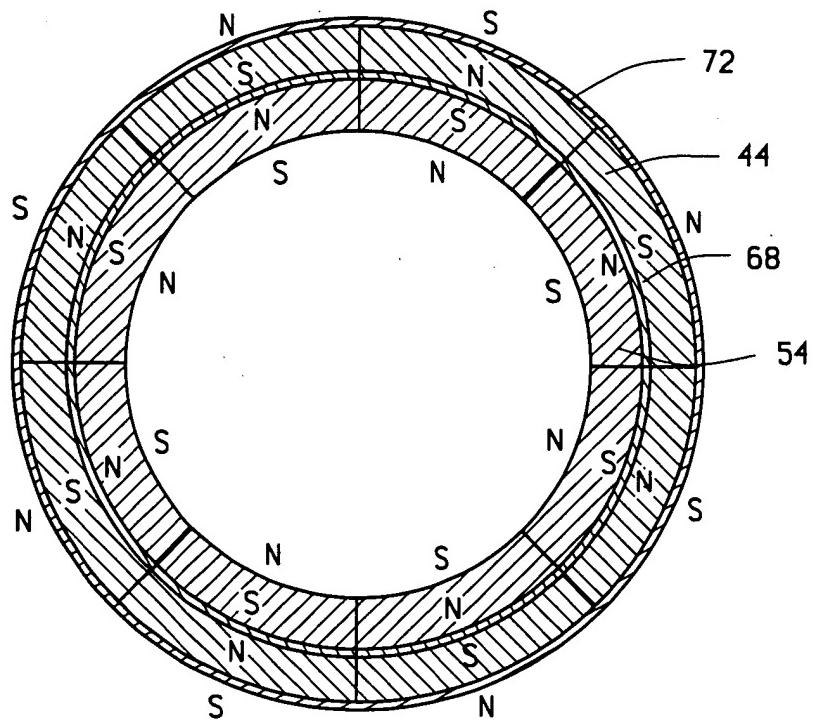

FIG. 6

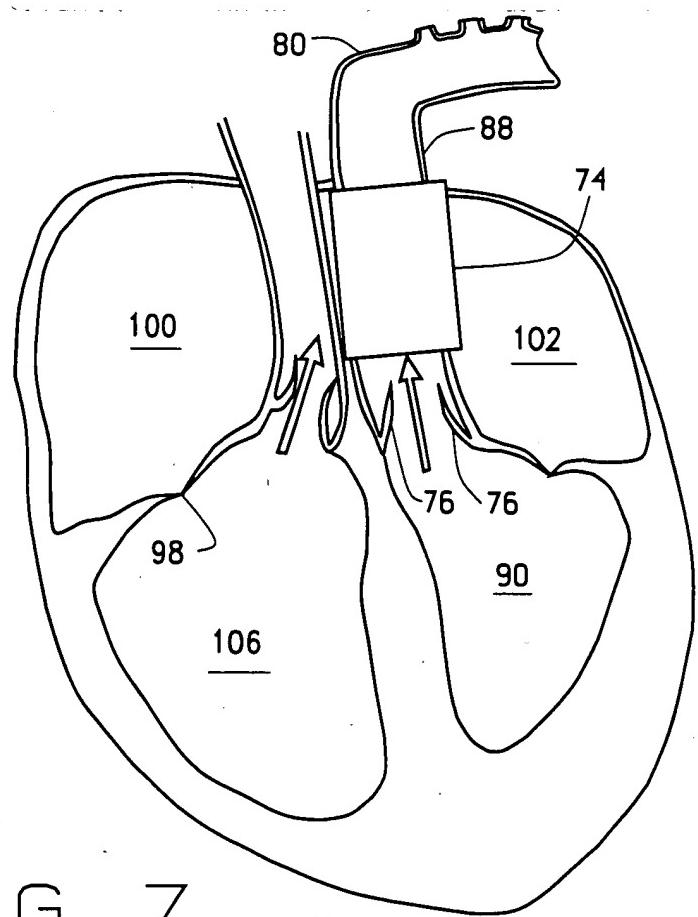

FIG. 7

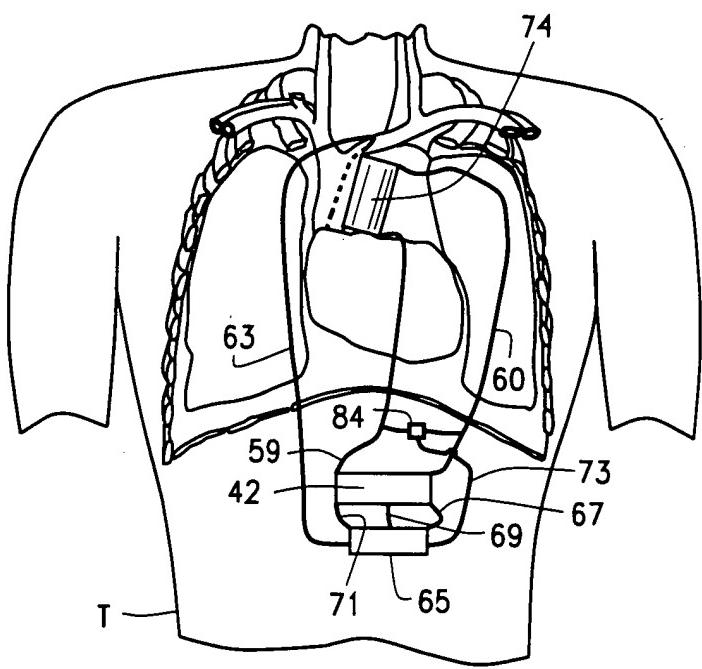

FIG. 8

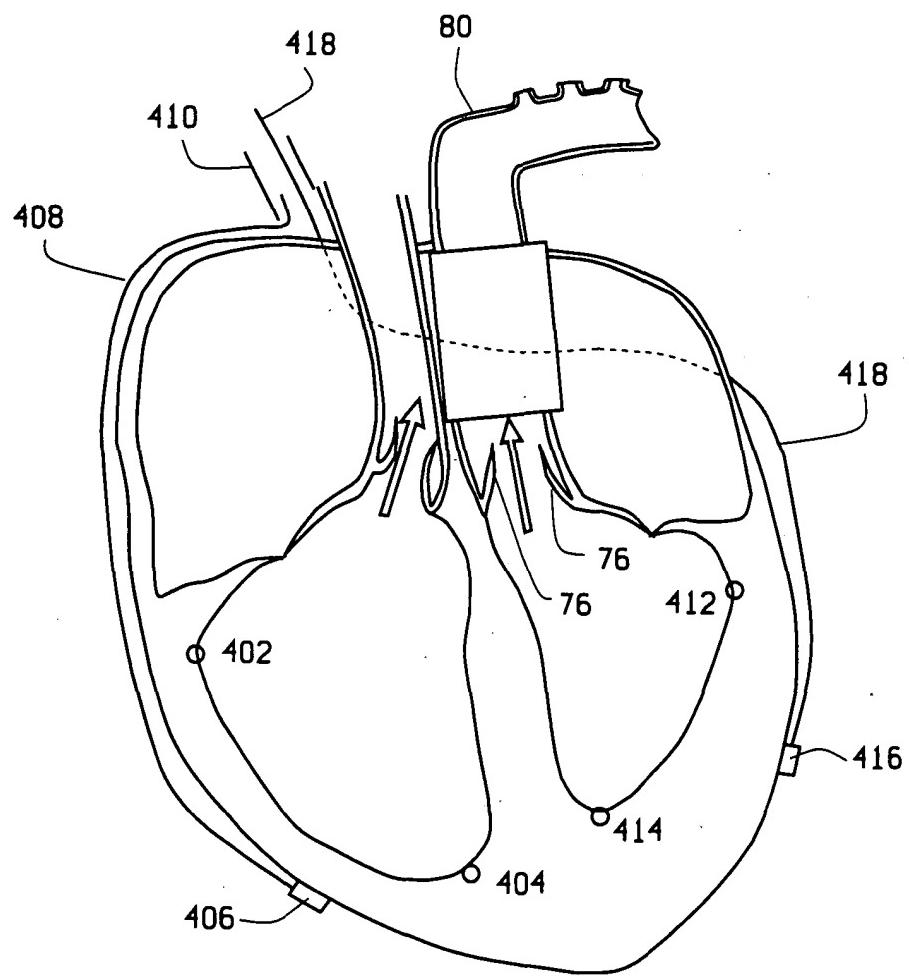

FIG. 9



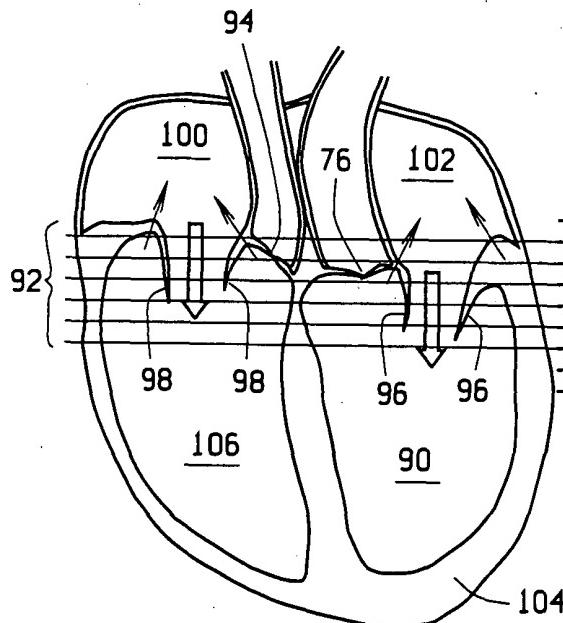

LATE DIASTOLE

FIG. 10



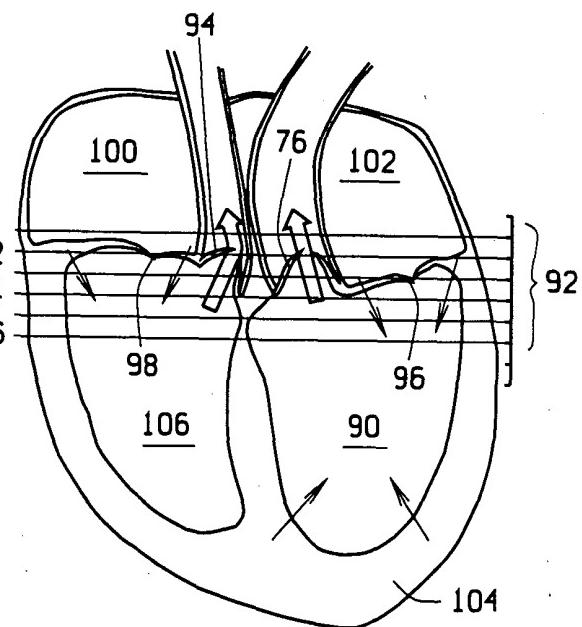

EARLY SYSTOLE

FIG. 11



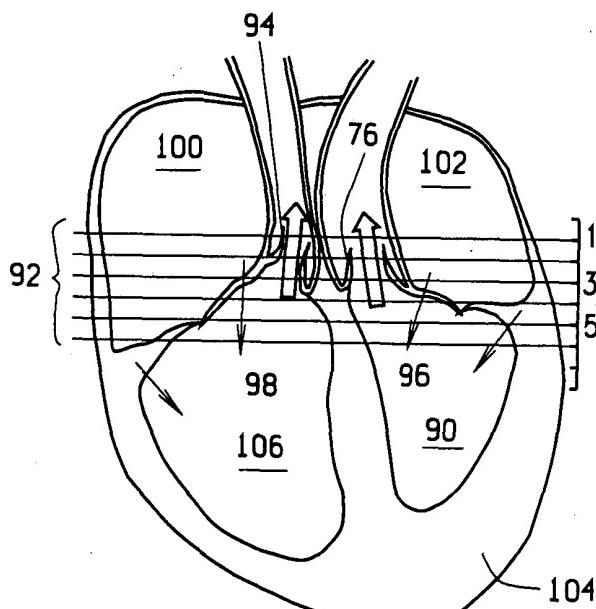

LATE SYSTOLE

FIG. 12



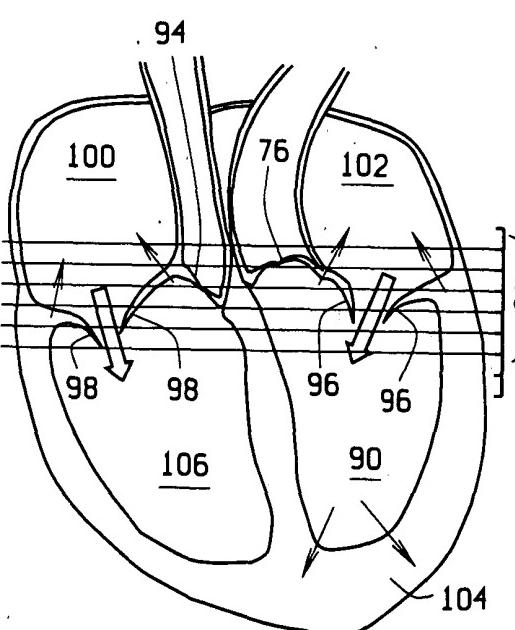

EARLY DIASTOLE

FIG. 13

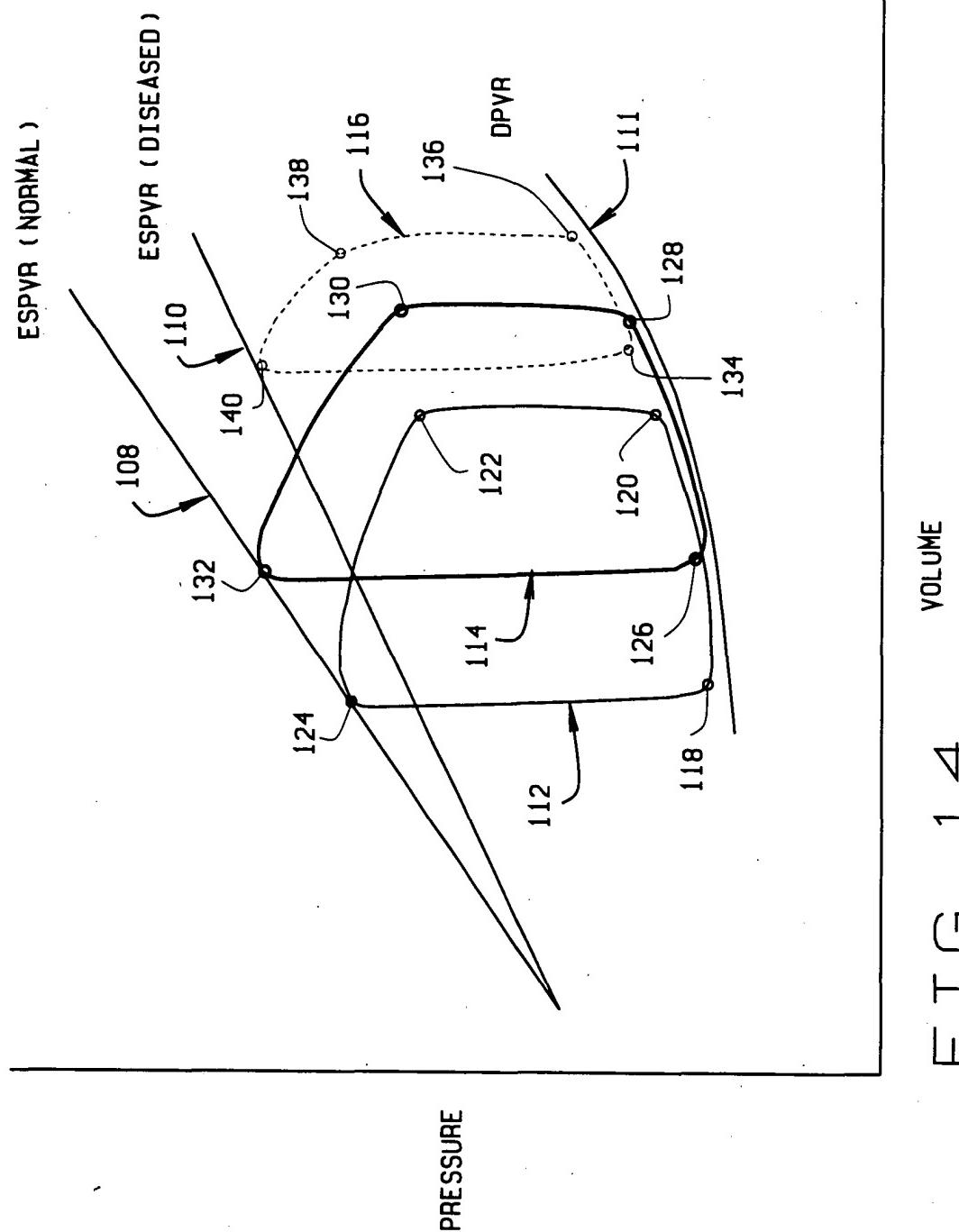

FIG. 14

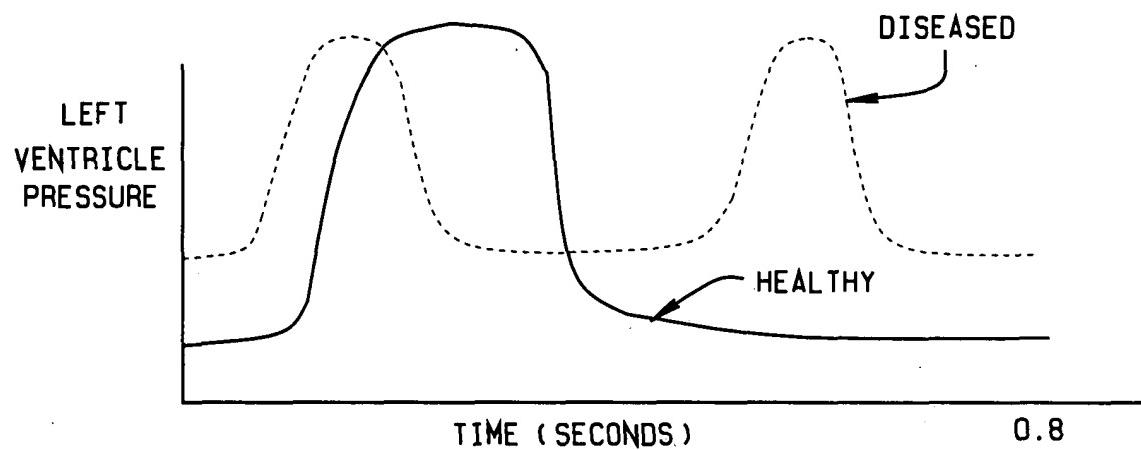

FIG. 15

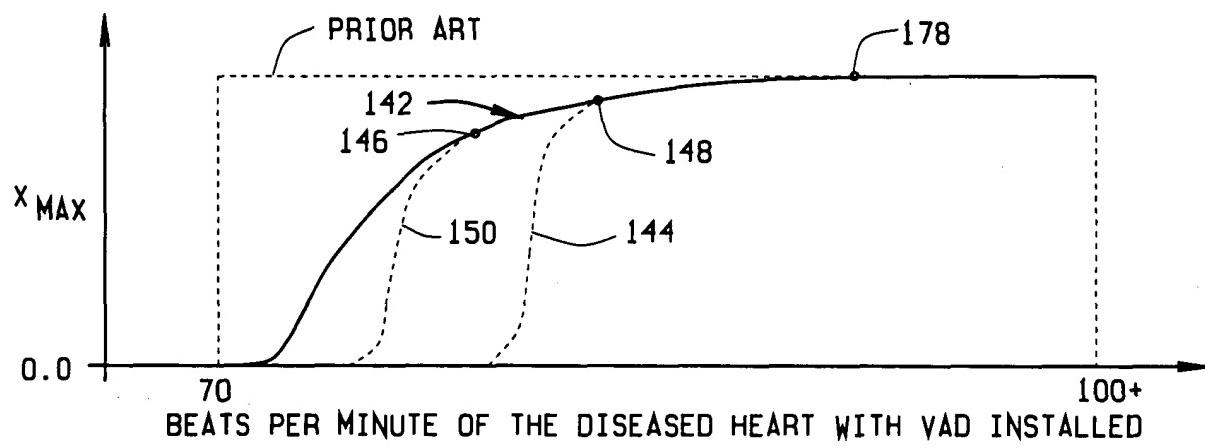

FIG. 16

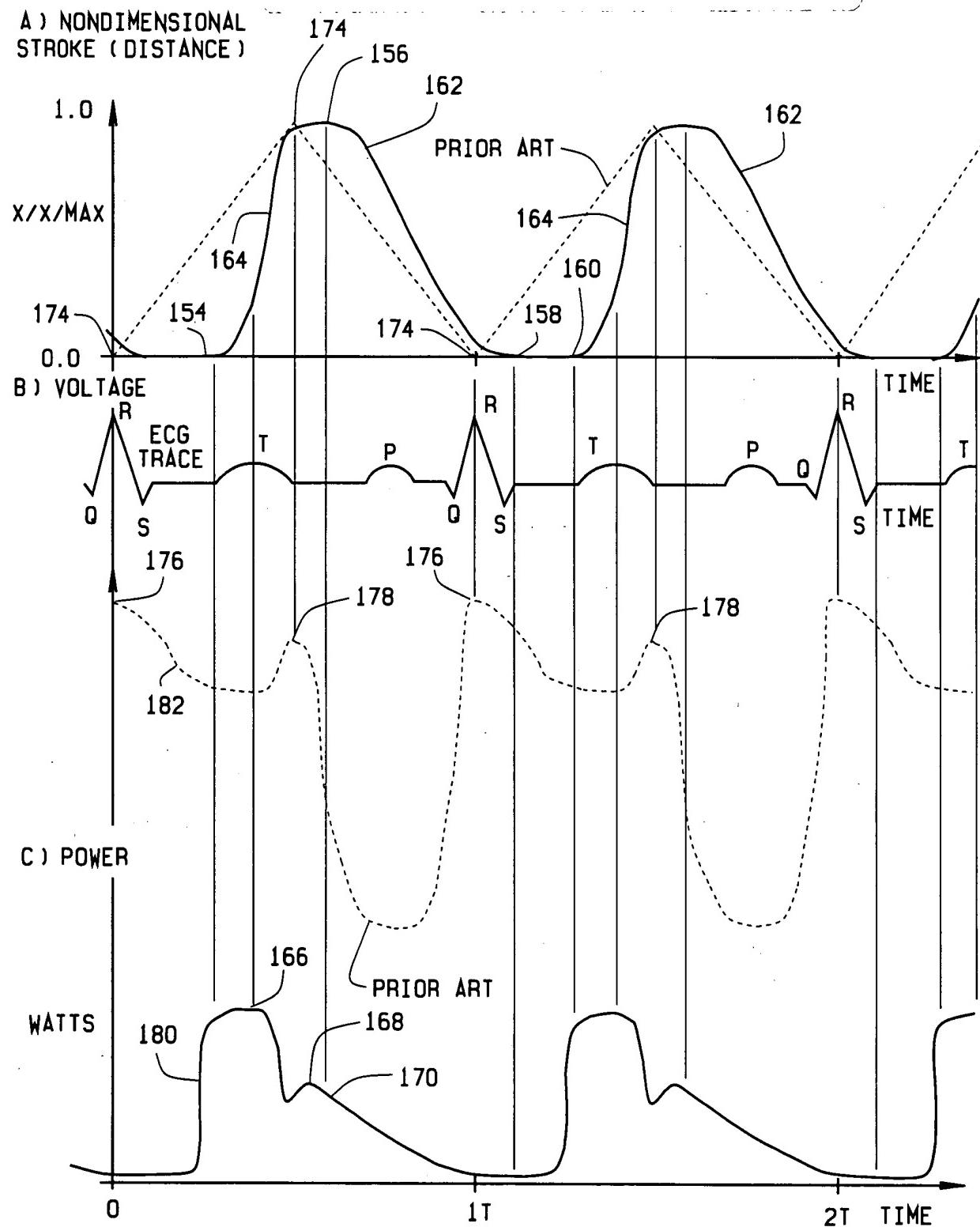

FIG. 17

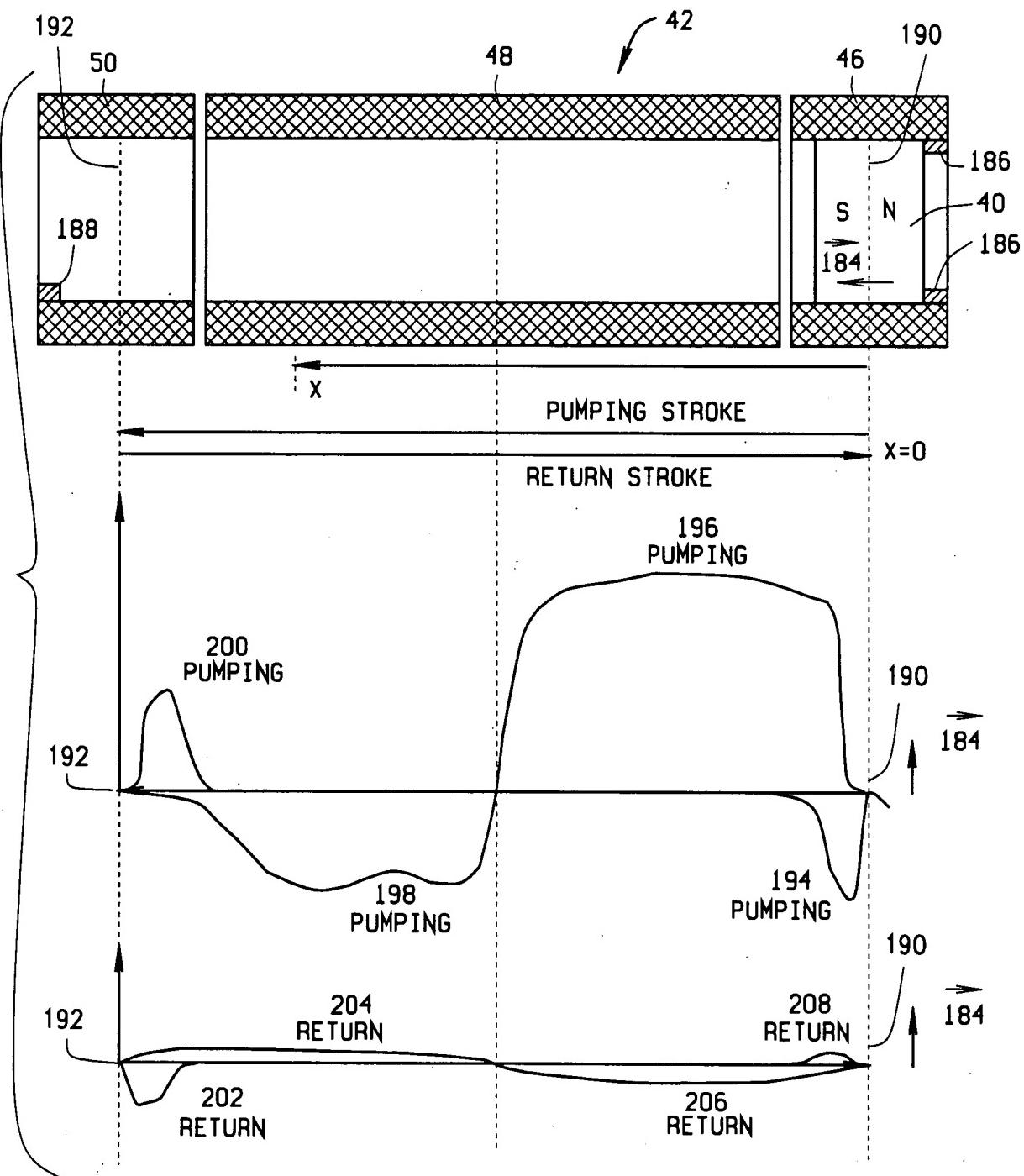

FIG. 18



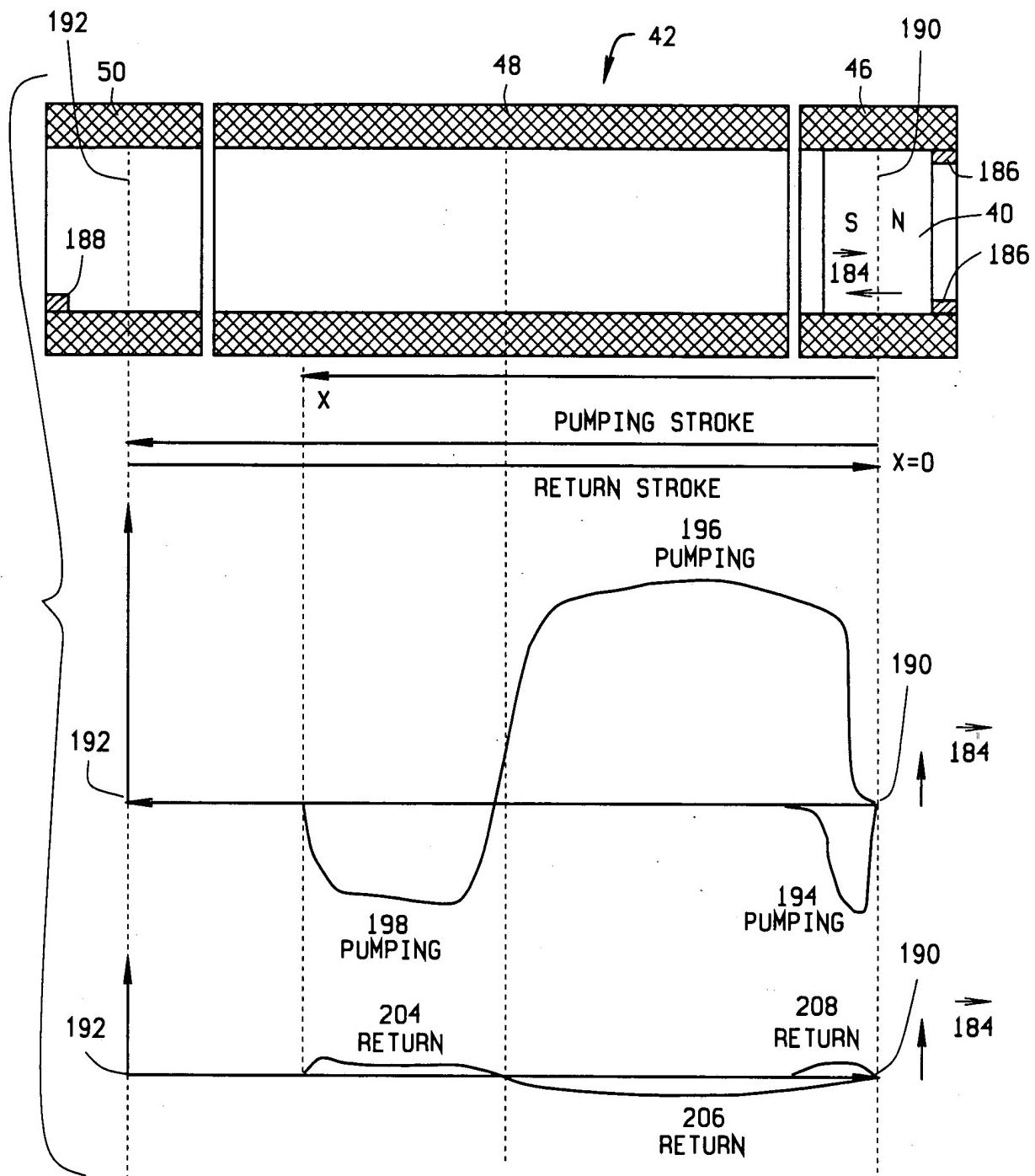

F I G . 1 9

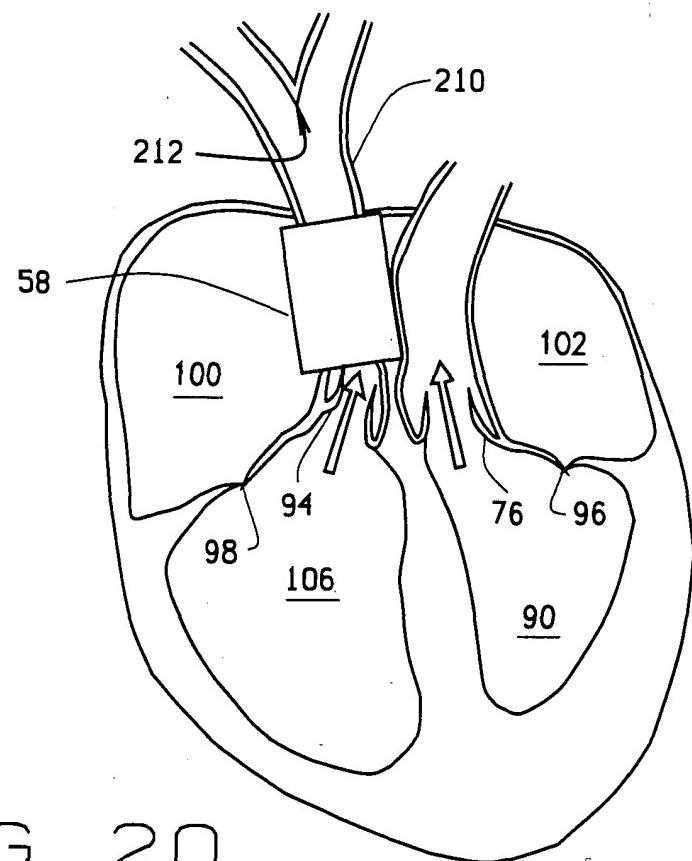

FIG. 20

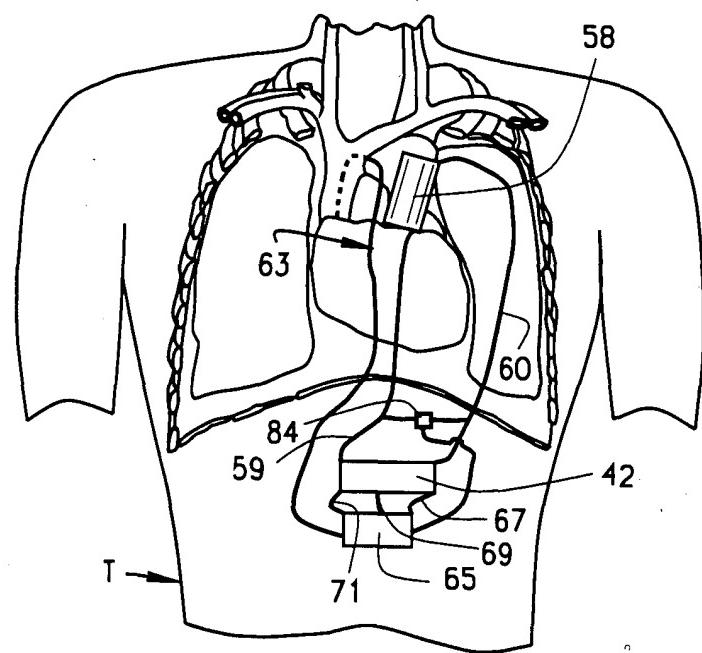

FIG. 21

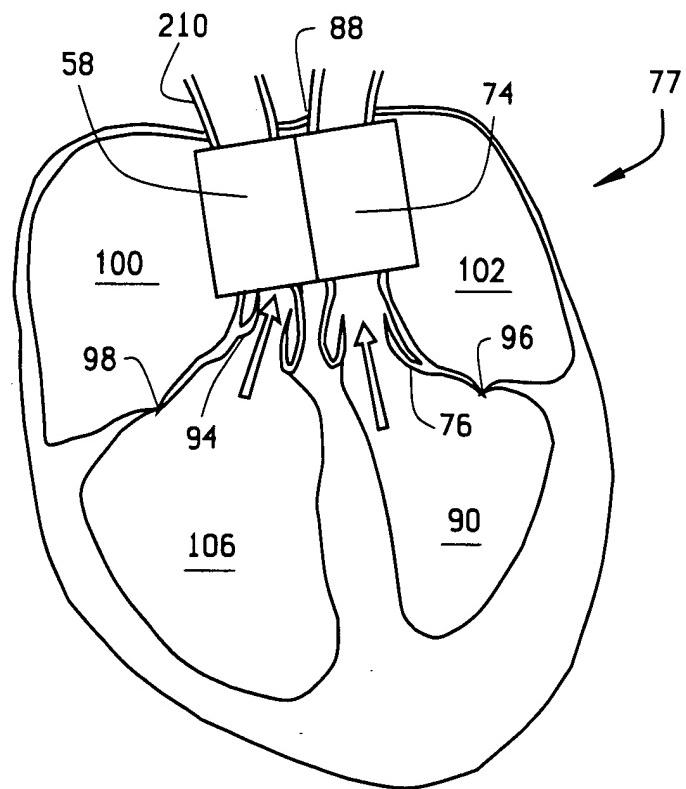

FIG. 22

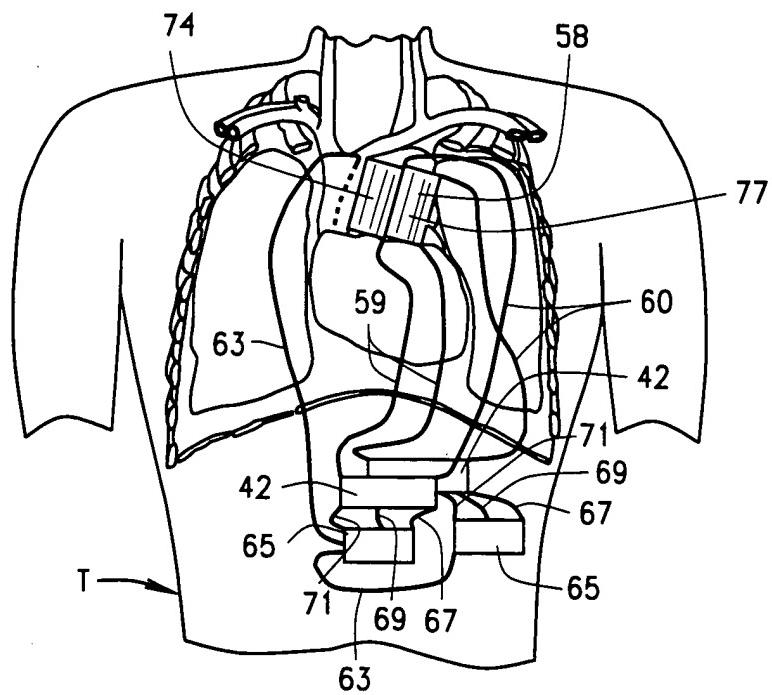

FIG. 23

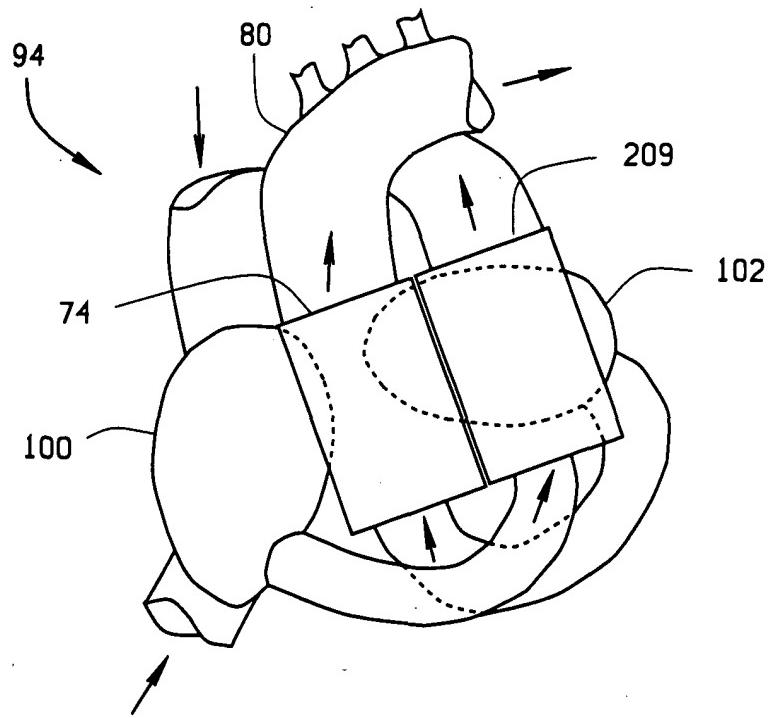

FIG. 24

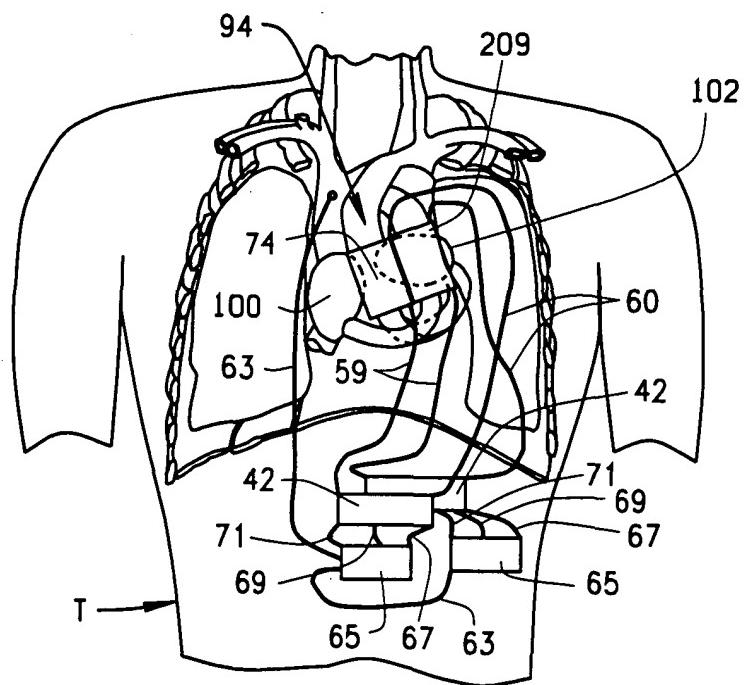

FIG. 25

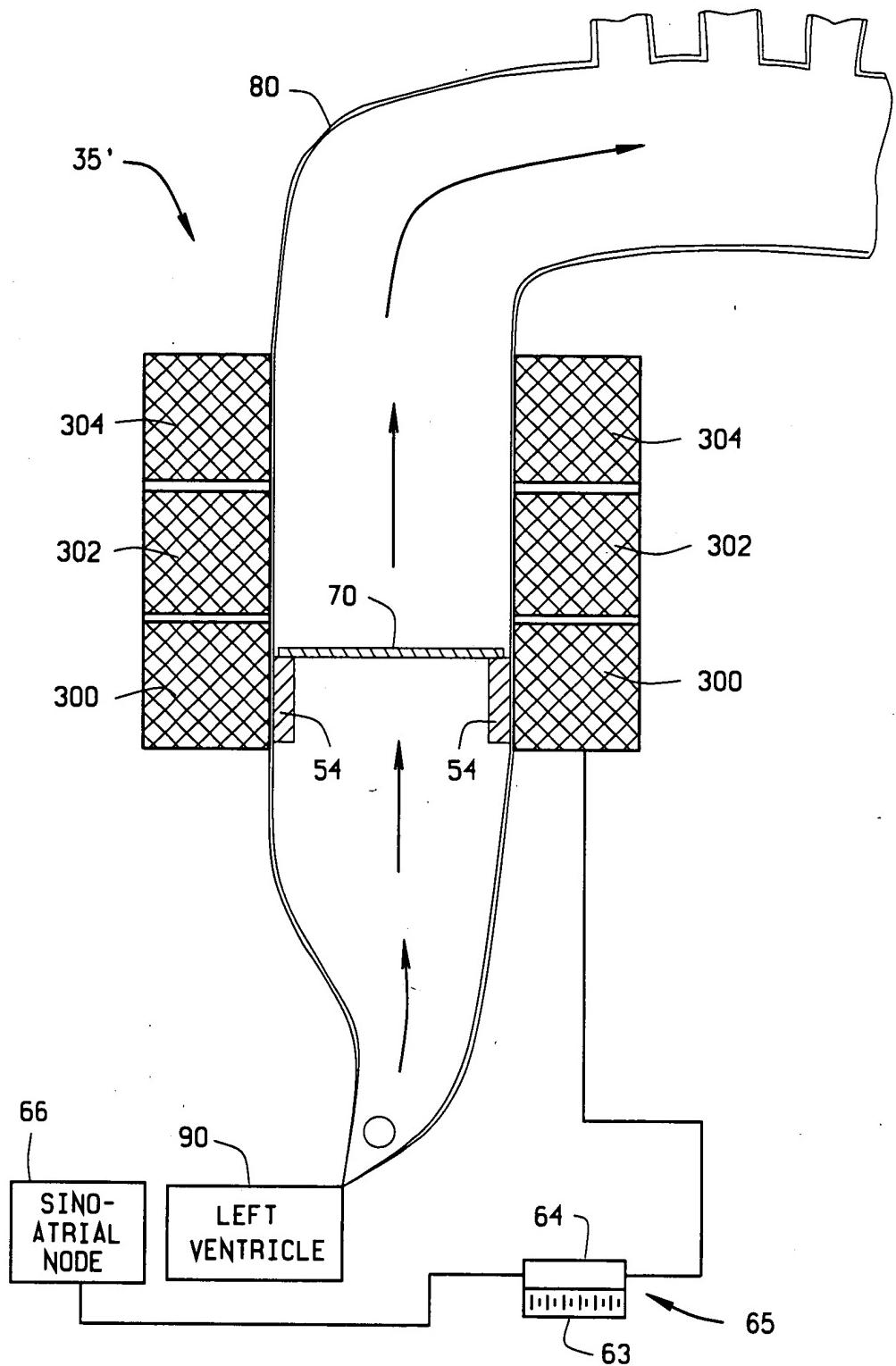

FIG. 26



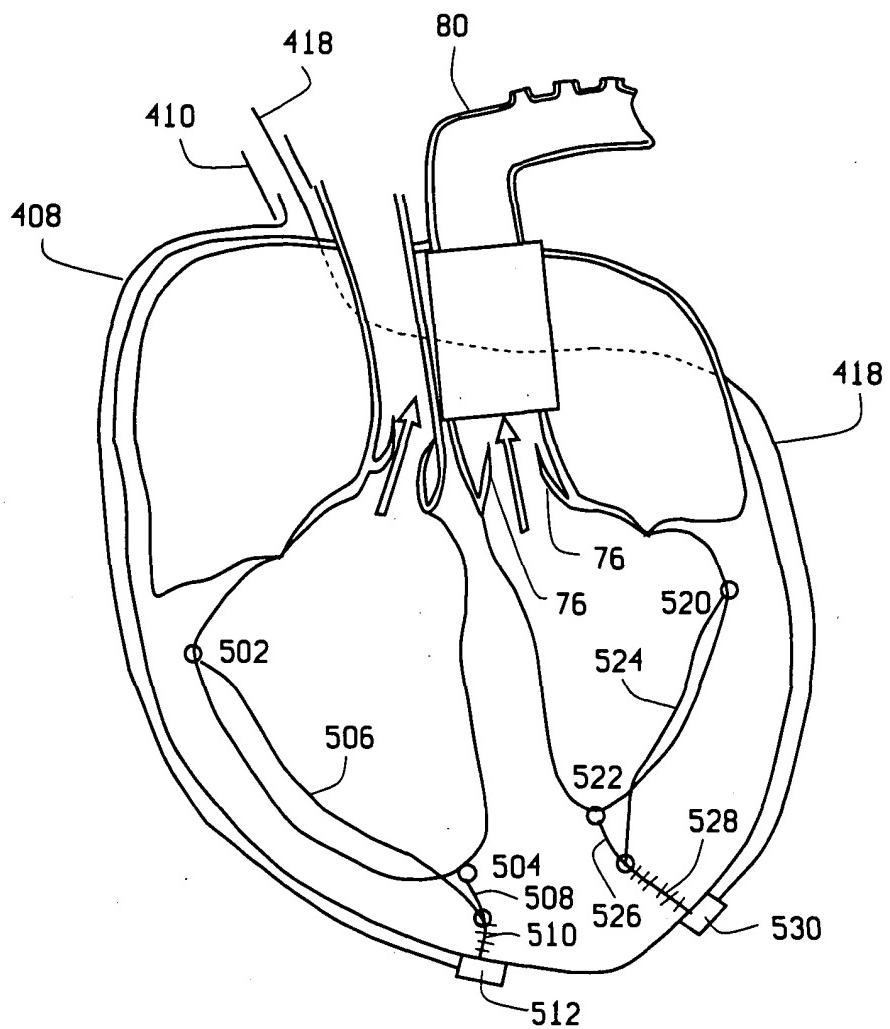

F I G . 27

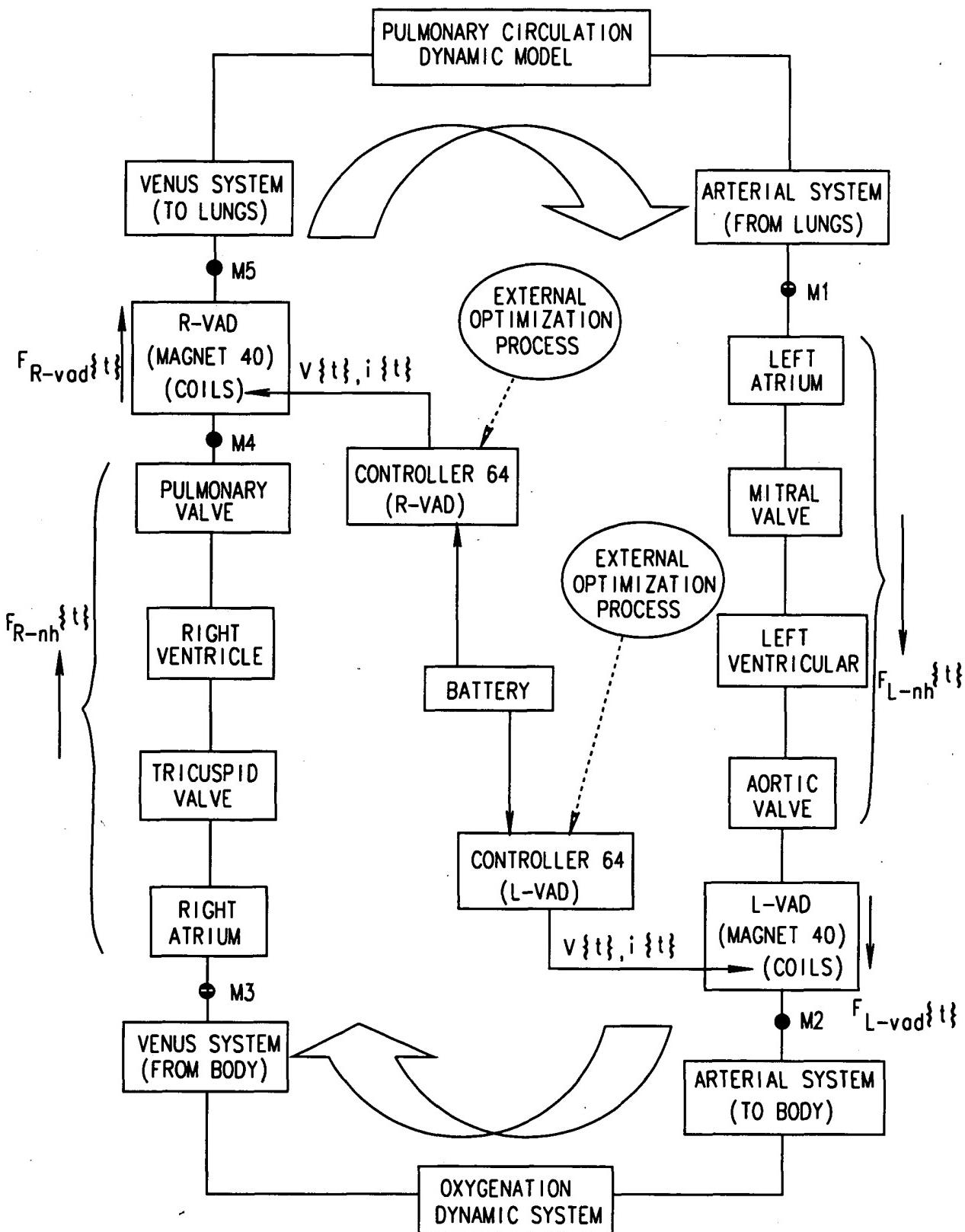

FIG. 28



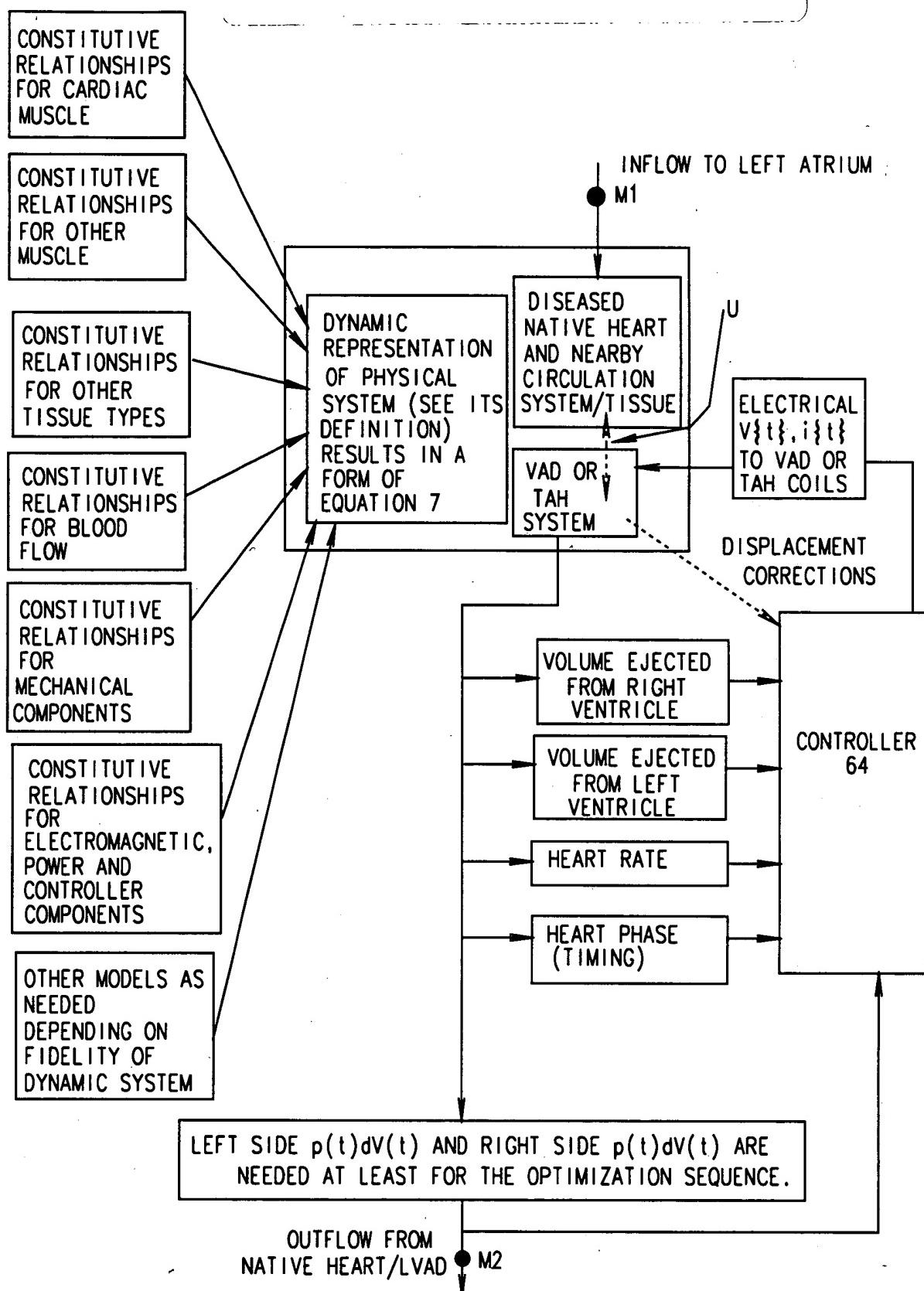

F I G . 29

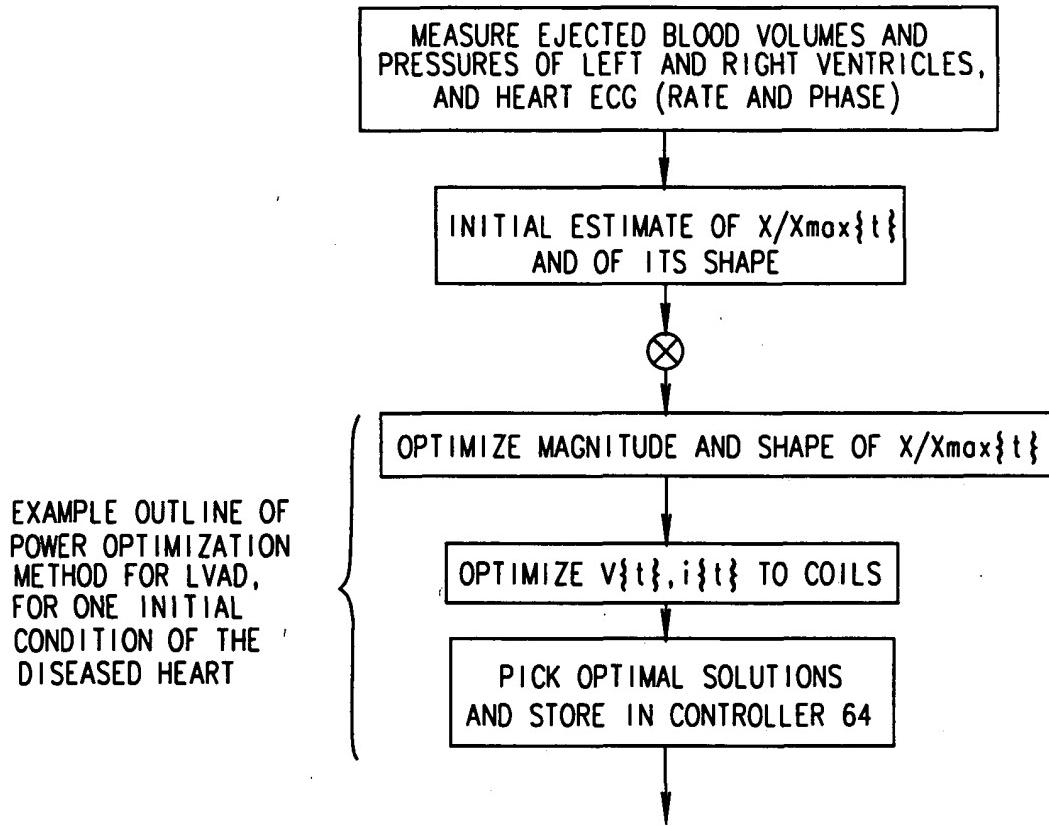

FIG. 30

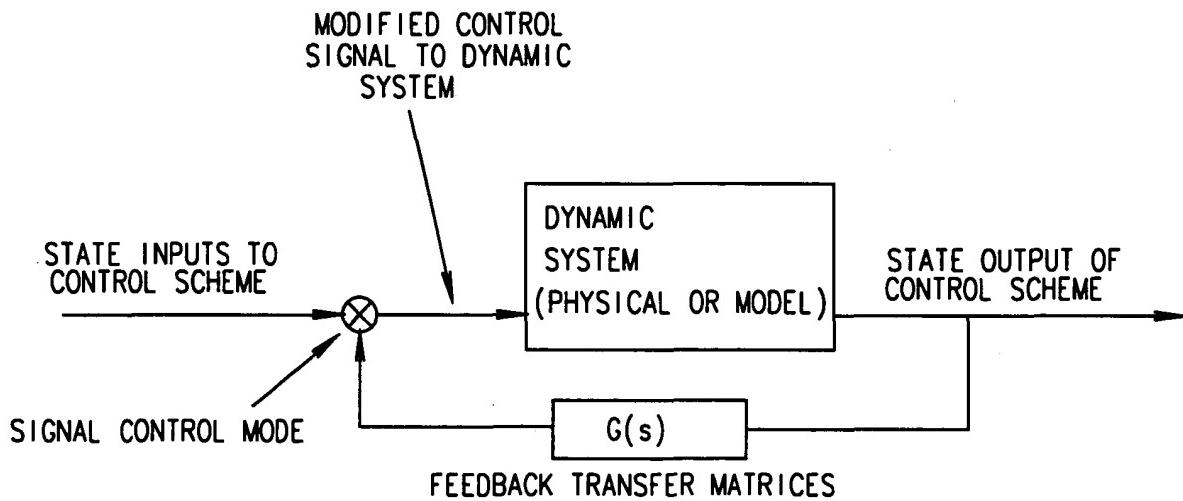

FIG. 31

